

## Fetal Echocardiography 2016 Job Task Analysis Summary Report

Copyright © 2017 Inteleos. All rights Reserved

## **Table of Contents**

ABOUT THE REPORT	3
METHODOLOGY	3
Survey Administration	3
Data Analysis	3
SURVEY RESULTS	4
Demographics and Backgrounds of Participants	4
Gender	4
Race and Ethnicity	4
Location of Practice	4
Level of Education	5
Work Experience	6
Work Environment	6
Content Outline and Task Descriptions	9

#### ABOUT THE REPORT

The American Registry for Diagnostic Medical Sonography (ARDMS) is the globally recognized standard of excellence in sonography. It is responsible for the preparation of valid and reliable certification examinations in sonography. The performance of job task analyses (JTAs) at the national and international levels assists ARDMS in evaluating the current practice expectations and performance requirements of the specialty. The 2016 Fetal Echocardiography (FE) JTA was designed to collect information on the sonography-related work activities sonographer registrants actually perform in practice. The results were used in the update of the test content outline that guides content distribution of the FE Examination. This report provides a summary of the methodology and survey results. It also includes the test content outline that resulted from the JTA.

### **METHODOLOGY**

A JTA Working Group consisting of nine (9) subject matter experts (SMEs) led this project. All nine JTA Working Group members were Assessment Oversight Team (AOT) members and volunteers. The JTA Working Group developed the job task analysis survey instrument consisting of 101 task (work activity) statements.

## **Survey Administration**

The survey was made available to participants as a web-based survey through the survey platform Qualtrics. An invitation to participate in the study was sent via email to the sonographers. ARDMS sent the job task analysis survey to 1,776 registrants credentialed since 2010. These registrants were selected randomly using a stratified sampling method so that the sample is representative of all ARDMS sonographer registrants in terms of specialty, gender, and geographic region. The survey was made available to the participants for two weeks between July 21st and August 3rd, 2016. The participants responded anonymously, and all responses were kept confidential.

A total of 1,252 (70.5% of those sampled) sonographers responded to the survey. Of these, 1,111 (88.7% of respondents) reported that they currently perform fetal echocardiography. The data analysis was based on the responses from the 1, 252 sonographers.

## **Data Analysis**

Respondents were asked the following questions for each task: How frequently do you perform the task in your practice, and how important is the task in affecting clinical decisions and patient outcomes? The frequency and importance rating scales were scored 1-5. The response options for the frequency scale were Never, Rarely, Occasionally, Often, and Frequently. The response options for the importance scale were Not Important, Somewhat Important, Moderately Important, Very Important, and Critically Important.

The frequency and importance rating scales were combined into a single measure of overall criticality (ranged from 0-16) using a hierarchical method where a particular value on the importance scale would outweigh or outrank all values on the frequency scale, with the exception of 'Never." Higher criticality values indicate the most critical tasks for a sonographer performing DMS exams. These criticality values were averaged for each task and rank ordered and reviewed by the JTA Working Group. In addition, the criticality values were summed within each domain to come up with the initial percentages of the examination content in each domain.

#### **SURVEY RESULTS**

# **Demographics and Backgrounds of Participants**

#### Gender

Approximately 92% of the respondents were female and 8% were male (Figure 1).

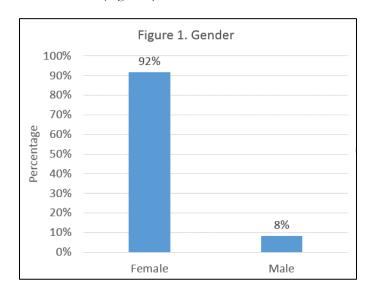

## **Race and Ethnicity**

Approximately 79% of respondents were white or Caucasian, 9% of respondents were Asian, and 3% black or African American. Additionally, 4% of respondents marked "other" and 3% declined to respond (Figure 2).

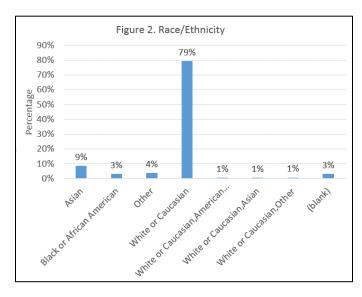

Note: Race/Ethnicities making up less than 1% of responses not shown.

#### **Location of Practice**

Of the respondents who reported the country in which they practice, 93% reported practicing in the United States, with the other 7% of respondents practicing in 18 other countries (Figure 3). Among US residents who provided the US state they practice in, over a third (38%) practiced in the southern region of the United States (as defined by the US Census Bureau) (Figure 4).

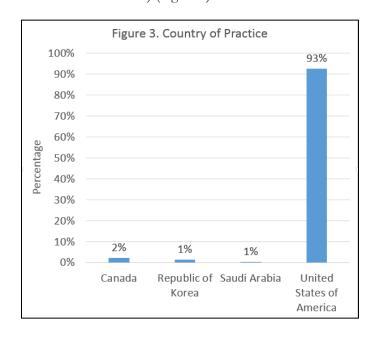

Note: Countries making up less than 1% of responses not shown.

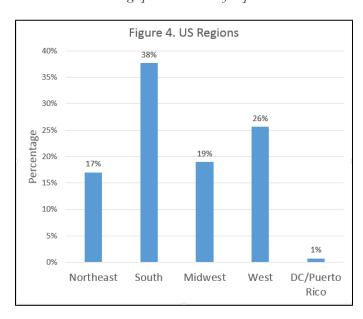

#### **Level of Education**

Approximately 42% of respondents had a bachelor's degree and 35% had an associate degree as their highest level of education (Figure 5). In sonography education, only 19% had a bachelor's degree or higher and 32% had an associate degree, with 34% of respondents having a certificate program as their highest level of sonography-specific education (Figure 6).

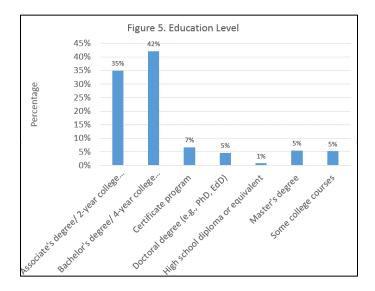

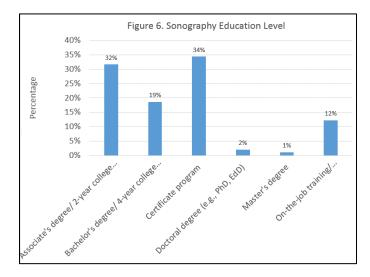

Most respondents (79%) had opportunities to continue their sonography education provided by their employers (Figure 7).

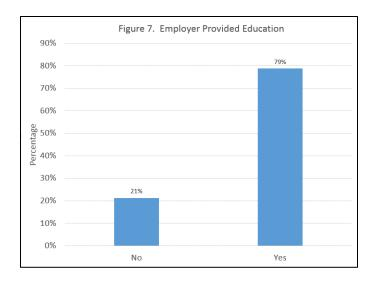

Almost all (92%) of respondents received the majority of their education in the United States, and the remaining 8% of respondents were educated in 19 other countries around the world (Figure 8).

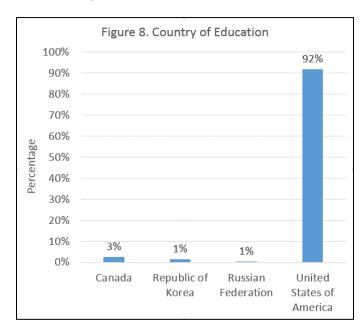

Note: Countries making up less than 1% of responses not shown.

### **Work Experience**

Approximately 34% of respondents had been practicing sonography for more than 20 years, and 24% had been practicing for 6 to 10 years (Figure 9). Approximately 32% of respondents are also sonography educators (Figure 10).

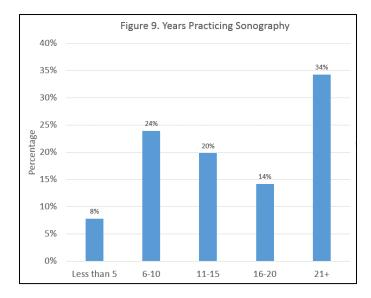

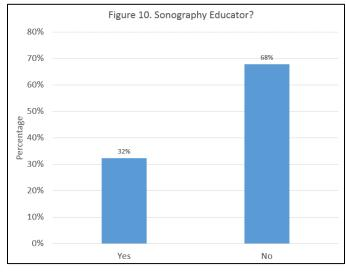

Most respondents (61%) performed less than 25 exams per month, and 10% performed more than 50 exams in an average month (Figure 11).

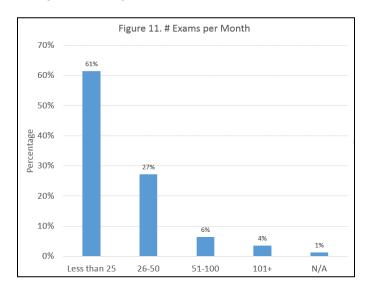

#### **Work Environment**

The respondents were asked to indicate the type of environment they perform most of their sonographic examinations in. Nearly half (49%) performed their exams in outpatient facilities (Figure 12).

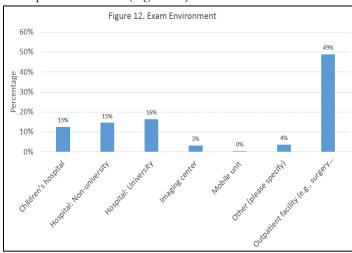

#### Page | 7

Additionally, a great majority of the respondents (89%) reported working in a lab that provides dedicated imaging (Figure 13). Respondents were asked, in their lab, who performed fetal echocardiography exams and who read the results, selecting all that apply. Most labs have RDMS-FE and RDCS-FE registered sonographers that perform exams (69% and 53%, respectively) (Figure 14). The majority of labs also have Maternal-Fetal Medicine physicians and cardiologists to read exam results (63% and 48%, respectively) (Figure 15).

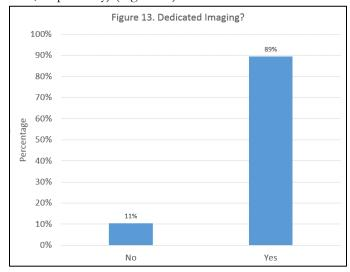

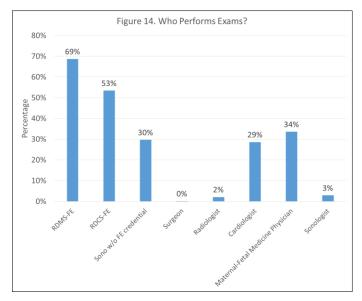

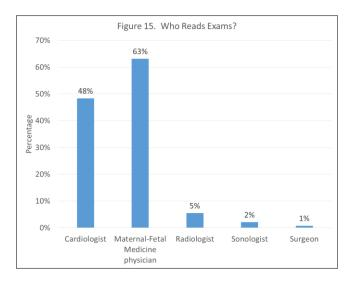

Note: Figure 14 and 15 sums are greater than 100% because respondents were asked to select all applicable items.

One-half (50%) of respondents reported that their labs did not require an FE credential to work in the lab, and half of the labs that did require an FE credential gave workers at least a year to obtain the credential (Figure 16).

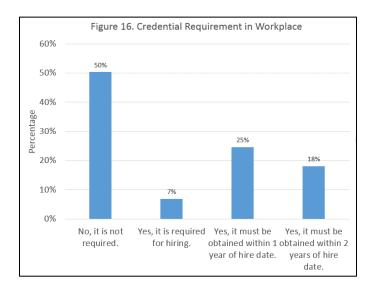

## Page | 8

Respondents reported working in labs with various numbers of sonographers. The most common number of sonographers in respondents' labs were 6 to 10 (36%) followed by less than 5 (30%) (Figure 17). Almost half of respondents' labs performed less than 50 exams per month (44%), with most labs performing 100 or more exams per month (Figure 18).

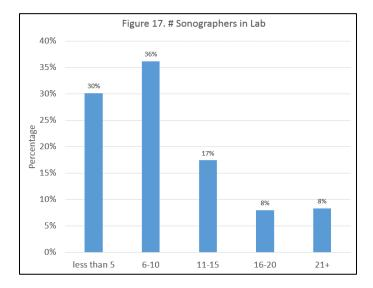

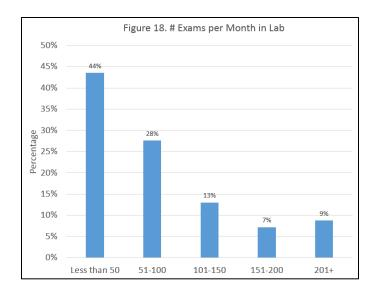

## **Content Outline and Task Descriptions**

Table 3 contains a summary of the content outline and Table 4 the detailed content outline including task descriptions.

Table 3. Summary of the content outline by domain

#	Domain	Subdomain	Percentage
1	Assess Anatomy	Assess anatomy and physiology	18%
Evaluate Pathology		Assess abnormal perfusion and function	21%
2 and Pathophysiology	Evaluate for congenital anomalies	21/0	
3	Integrate Data Assess fetal diagnostic images 31%		31%
4	Perform the Exam	Gather pertinent medical history prior to the exam	30%

Note. Exam forms built to this outline may not match approved percentages exactly.

Table 4. Content Outline Breakdown by Domain, Subdomain, and Task

1.	Assess Anatomy 18%	Knowledge and/or skill related to assessing anatomy	
1.A.	Assess anatomy and physiology		
1.A.1.	Assess for normal embryologic development (e.g., timing of development, early chamber development, normal septal formation)	Understanding of cardiac embryology and its major components (e.g., ventricular looping, atrioventricular junction development,	
1.A.2.	Evaluate situs, axis, and position	conal/infundibular development, truncal/semilunar valve development)	
1.A.3.	Evaluate fetal anatomic structures related to the abdomen/pelvis (e.g., inferior vena cava, ductus venosus, hepatic veins, stomach, bladder, spleen)	Understanding of methodology for determining situs, axis, and position  Ability to differentiate between pages land	
1.A.4.	Evaluate fetal anatomic structures related to the chest/thorax (e.g., lungs, esophagus, trachea)	Ability to differentiate between normal and abnormal positioning Knowledge of normal fetal abdominal and thoracic	
1.A.5.	Evaluate tissues composing the heart (e.g., pericardium, myocardium)	anatomy Ability to recognize the fetal abdomen, femur, liver,	
1.A.6.	Evaluate cardiac chambers	bladder, and other gross anatomy	
1.A.7.	Evaluate septa (e.g., atrial, ventricular, and arterial septa)	Ability to measure extracardiac structures such as biparietal diameter (BPD), head circumference	
1.A.8.	Evaluate valves (e.g., atrioventricular and semilunar valves)	(HC), abdominal circumference (AC), and femur length (FL)	
1.A.9.	Evaluate systemic veins and arteries	Knowledge of normal and abnormal fetal cardiac	
1.A.10.	Evaluate pulmonary veins and arteries	anatomy Knowledge of fetal aortic arch anatomy, including	
1.A.11.	Evaluate aortic arch	brachiocephalic artery origins and course	
1.A.12.	Evaluate ductal arch (e.g., ductus arteriosus)	Knowledge of normal and abnormal fetal patent ductus arteriosus	

2.	Evaluate Pathology and Pathophysiology 21%	Knowledge and/or skill related to evaluating pathology and pathophysiology	
2.A.	Assess abnormal perfusion and function		
2.A.1.	Assess for signs of fetal distress	Knowledge of normal, abnormal fetal and	
2.A.2.	Evaluate for the presence of fetal cardiomyopathies	fetoplacental hemodynamics	
2.A.3.	Evaluate for the presence of fetal dysrhythmias	Knowledge of congenital heart disease associated with various genetic syndromes Knowledge and recognition of differences and key features associated with cardiac malposition, including atrial malposition, ventricular malposition, and great artery malposition	
2.B.	Evaluate for congenital anomalies		
2.B.1.	Evaluate for abnormalities related to genetic syndromes (e.g., Down, Noonan, Turner)		
2.B.2.	Evaluate for cardiac malpositioning (e.g., mesocardia, levoposition, ambiguous, inversus)	Knowledge and recognition of normal and abnormal fetal atrioventricular junction, fetal atrial septum,	
2.B.3.	Evaluate for cardiac septal defects	and fetal ventricular septum	
2.B.4.	Evaluate for left-sided cardiac anomalies	Knowledge and recognition of normal and abnormal	
2.B.5.	Evaluate for right-sided cardiac anomalies	left atrium, mitral valve, left ventricle, left	
2.B.6.	Evaluate for conotruncal anomalies	ventricular outflow tract, aortic valve, and aortic arch	
2.B.7.	Evaluate for systemic venous anomalies	Knowledge and recognition of normal and abnormal	
2.B.8.	Evaluate for pulmonary venous anomalies	right atrium, tricuspid valve, right ventricle, right	
2.B.9.	Evaluate aortic arch anomalies	ventricular outflow tract (RVOT), and pulmonary	
2.B.10.	Evaluate ductal arch abnormalities (e.g., ductus arteriosus)	valve Knowledge and recognition of conotruncal	
2.B.11.	Evaluate for the presence of congenital cardiac masses	anomalies such as tetralogy of Fallot, truncus arteriosus, double outlet right ventricle, and dextro-transposition of the great arteries (d-TG Knowledge and recognition of normal and abnorm fetal systemic veins Knowledge and recognition of normal and abnorm fetal pulmonary veins Knowledge and recognition of the three-vessel viet the three-vessel trachea view, and the aortic ar long axis view Knowledge and recognition of common fetal congenital cardiac masses and echocardiograph characteristics Knowledge and recognition of features of different types of fetal cardiomyopathies Knowledge of normal fetal heart rate and rhythm, and recognition of abnormalities such as complete heart block, premature atrial and ventricular contractions, and tachyarrhythmias (e.g., fetal supraventricular tachycardia and atriflutter)	

3.	Integrate Data 31%	Knowledge and/or skill related to integrating data
3.A.	Assess fetal diagnostic images	
3.A.1.	Assess fetal cardiac function	Knowledge of normal fetal cardiac hemodynamics
3.A.2.	Assess fetal hemodynamics	and normal fetal heart rate
3.A.3.	Assess fetal heart rhythm	Knowledge of normal fetal heart rhythm
3.A.4.	Use Doppler to evaluate fetal heart rate	Knowledge and recognition of abnormal fetal cardiac rhythm and rate
3.A.5.	Use M-mode to evaluate fetal heart rate	Knowledge of cardiac electrical conduction system
3.A.6.	Measure mechanical PR intervals	Knowledge of normal fetal anatomy of thoracic and
3.A.7.	Evaluate for normal and abnormal fluid collection (e.g., pericardial effusion, ascites, pleural effusion, skin edema)	abdominal cavities  Knowledge of normal fetal anatomic measurements  Knowledge of appropriate measurements of cardiac
3.A.8.	Perform two-dimensional measurements to assess pathology	structures Knowledge of appropriate color and spectral
3.A.9.	Perform measurements of chamber size using two- dimensional or M-mode techniques	Doppler techniques to assess fetal hemodynamics
3.A.10.	Perform Doppler measurements to assess pathology	Recognition of abnormal fluid collections in the fetus
3.A.11.	Perform measurements of valves	Knowledge of M-mode evaluation Recognition and knowledge of artifacts, e.g., 2-D,
3.A.12.	Perform measurements of vessels	color, and Doppler
3.A.13.	Use color Doppler to assess ductal arch and flow	,
3.A.14.	Use color and spectral Doppler to assess for valvular regurgitation	
3.A.15.	Use spectral Doppler to assess blood flow across cardiac valves	
3.A.16.	Use spectral Doppler to assess blood flow in cardiac vessels	
3.A.17.	Use spectral Doppler to assess ductus arteriosus	
3.A.18.	Use spectral Doppler to assess ductus venosus	
3.A.19.	Use spectral Doppler to assess umbilical artery	
3.A.20.	Use spectral Doppler to assess umbilical vein	
3.A.21.	Perform measurement of cardiothoracic (CT) ratio	
3.A.22.	Perform fetal biometric measurements (e.g., abdominal circumference (AC), biparietal diameter (BPD), femur length (FL), and head circumference (HC))	
3.A.23.	Use color Doppler and power Doppler to assess cardiac blood flow	
3.A.24.	Use spectral Doppler to assess middle cerebral artery (MCA)	
3.A.25.	Recognize and inform the supervising physician of findings of an emergent nature	

4.	Perform the Exam 30%	Knowledge and/or skill related to performing the exam
4.A.	Gather pertinent medical history prior to the exam	
4.A.1.	Review referral information and clarify pertinent data and indications for exam (e.g., review lab work and prior sonographic studies)	Understanding of indications for fetal echocardiogram exams, including patient history, lab tests, and previous imaging
4.A.2.	Correlate indication(s) with the order using existing data (e.g., previous images, imaging reports, lab values, written patient history) to identify risk factors for fetal heart disease	Knowledge of universal precautions Knowledge of caval compression syndrome Understanding of system settings to optimize two- dimensional and Doppler evaluation of fetal
4.A.3.	Interview the patient to identify additional risk factors for fetal heart disease	cardiac structure and function Ability to evaluate the number of fetuses
4.B.	Perform ultrasound exam	Knowledge of fetal position evaluation  Knowledge of normal and abnormal fetal abdominal
4.B.1.	Practice universal precautions	and thoracic anatomy
4.B.2.	Explain procedure and educate patient on signs and symptoms of positional discomfort	Ability to obtain and recognize normal cardiac anatomy in various views
4.B.3.	Prepare and monitor the patient	,
4.B.4.	Select transducer and console settings appropriate for the exam	
4.B.5.	Determine the number of fetuses	
4.B.6.	Determine fetal position	
4.B.7.	Determine visceral-atrial situs	
4.B.8.	Obtain four-chamber view (e.g., apical, subcostal)	
4.B.9.	Obtain short axis views (e.g., ventricles, great vessels)	
4.B.10.	Obtain cardiac left ventricular outflow tract (LVOT) long axis view	
4.B.11.	Obtain cardiac right ventricular outflow tract (RVOT) long axis view	
4.B.12.	Determine orientation and relationship of the great vessels using various cardiac views	
4.B.13.	Obtain views of branch pulmonary arteries	
4.B.14.	Obtain views of systemic veins (e.g., bicaval view)	
4.B.15.	Obtain views of pulmonary veins	
4.B.16.	Obtain three-vessel-and-trachea view	
4.B.17.	Obtain various views of the arches (i.e, aortic, ductal)	